

CosmoDerma





Images/Instrument in Dermatology/Dermatosurgery

Nodule on upper back

Arunachalam Narayanan¹, Devinder Mohan Thappa¹, Nachiappa Ganesh Rajesh²,

Department of Dermatology and STD, Department of Pathology, Jawaharlal Institute of Postgraduate Medical Education and Research, Gorimedu, Puducherry - 605006, India



*Corresponding author: Arunachalam Narayanan Department of Dermatology and STD, Jawaharlal Institute of Postgraduate Medical Education and Research, Gorimedu,

Puducherry - 605006, India

narayanan359@gmail.com

Received: 12-May-2021 Accepted: 13-May-2021 Published: 21-May-2021

DOI

10.25259/CSDM_10_2021

Quick Response Code:



A 50-year-old male patient presented to us with a well-defined, skin-coloured, painless nodule over the left scapular area which was gradually increasing in size for the last 1 year. Differential diagnosis of dermatofibroma, neurofibroma, lipoma, leiomyoma, and benign appendageal tumors were considered. The nodule was excised and histopathological examination of the sections revealed branching nests of basaloid cells in a cribriform pattern admixed with keratin horn cysts [Figure 1(a-b)]. These basaloid cells have a round-to-oval hyperchromatic nuclei and scant cytoplasm. There was no atypia, mitosis, or necrosis. Multiple cleft-like spaces were seen within the tumour stroma and in the surrounding tissue [Figure 2(a-c)]. A diagnosis of trichoblastoma was made based on the histopathological findings. Trichoblastoma is a rare tumor of follicular bulbar differentiation presenting as a skin-coloured, papule or nodule over the face or upper trunk. On histopathology, it can be differentiated from basal cell carcinoma (BCC) by the presence of stromal cleft and papillary mesenchymal bodies. In addition, absence of epithelial stromal cleft, mitosis, atypia, and necrosis favors a diagnosis of trichoblastoma over BCC. It is a benign condition treated with excision, laser, or electrosurgical destruction.

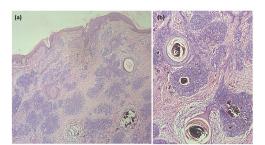

Figure 1: (a) Tumor arising in continuity with the epidermis with basaloid tumour cells admixed with keratin horn cysts. (Haematoxylin and Eosin stain, \times 40). (b) Higher magnification of the tumor with basaloid tumour cells surrounding hair follicles. There is no evidence of atypia, mitosis, or necrosis. The surrounding stroma is cellular with cleft-like spaces at the interface of tumour with the stroma. (Haematoxylin and Eosin stain, × 200).

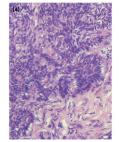

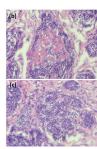

Figure 2: (a) Prominent palisading of the basaloid tumour cells with adjacent cellular stroma (Haematoxylin and Eosin stain, × 400). (b) Basaloid tumor cells arranged in cribriform pattern with thickened basement membrane (Haematoxylin and Eosin stain, \times 400). (c) Basaloid tumor cells with no evidence of nuclear atypia, pleomorphism, or mitotic activity (Haematoxylin and Eosin stain, \times 400).

How to cite this article: Narayanan A, Thappa DM, Rajesh NG. Nodule on upper back. Cosmoderma 2021;1:7.

This is an open-access article distributed under the terms of the Creative Commons Attribution-Non Commercial-Share Alike 4.0 License, which allows others to remix, tweak, and build upon the work non-commercially, as long as the author is credited and the new creations are licensed under the identical terms. ©2021 Published by Scientific Scholar on behalf of Cosmo Derma