

CosmoDerma





Visual Treats in Dermatology

Acanthosis nigricans localized to areas of healing psoriatic plaques

Athira Sudhesan¹, Pradeep S. Nair²

¹Department of Dermatology, Government T. D. Medical College Alappuzha, Alappuzha, ²Department of Dermatology and Venereology, Government Medical College, Thiruvananthapuram, Kerala, India.



*Corresponding author: Pradeep S. Nair, Department of Dermatology and Venereology, Government Medical College, Thiruvananthapuram, Kerala,

dvmchtvm@yahoo.co.in

Received: 13 June 2023 Accepted: 26 June 2023 Published: 06 July 2023

DOI

India.

10.25259/CSDM_117_2023

Quick Response Code:



A 36-year-old female, a case of psoriasis on methotrexate for the past 4 months, noticed hyperpigmented areas arising from the center of the healing plaques. The patient had no history of diabetes or thyroid disorders and was not obese. On examination, there were scaly well-defined plaques of psoriasis on the upper limbs and upper back, the central area showing clearing and replaced by hyperpigmented velvety plaques [Figure 1a and b]. The patient also had acanthosis nigricans (ANs) on the nape of the neck, but not elsewhere. A skin biopsy from the center of the plaques was consistent with AN [Figure 2]. ANs in healing psoriatic plaques have been reported after adalimumab therapy, but due to methotrexate has not been reported.[1] The localization of AN in healing psoriasis could be due to recovery of pigment signaling initiated by drugs.[1] This localization of AN in areas of healing psoriatic plaques could also be to "locus minoris resistentiae," the feature of certain dermatosis to appear and localized to areas of another

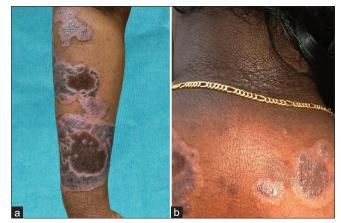

Figure 1: (a) Healing psoriatic plaques with center showing hyperpigmented velvety plaques on the upper limbs and upper back, (b) Acanthosis nigricans on the nape.

This is an open-access article distributed under the terms of the Creative Commons Attribution-Non Commercial-Share Alike 4.0 License, which allows others to remix, transform, and build upon the work non-commercially, as long as the author is credited and the new creations are licensed under the identical terms. ©2023 Published by Scientific Scholar on behalf of CosmoDerma

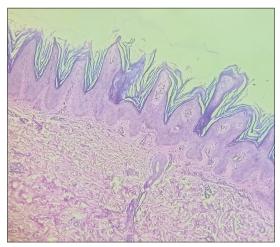

Figure 2: Skin biopsy showing hyperkeratosis, papillomatosis, and normal pigmentation of basal layer diagnostic of acanthosis nigricans, H&E ×400.

dermatosis or scar tissue due to dermal matrix damage, and abnormal trafficking of lymphocytes.[1]

Declaration of patient consent

The authors certify that they have obtained all appropriate patient consent.

Financial support and sponsorship

Nil.

Conflicts of interest

There are no conflicts of interest.

REFERENCE

Müller GP, Milman LD, Boff AL, De Carvalho AV. Acanthosis nigricans in areas of resolving psoriatic plaques after adalimumab therapy. J Clin Exp Dermatol Res 2016;7: 367-70.

How to cite this article: Sudhesan A, Nair PS. Acanthosis nigricans localized to areas of healing psoriatic plaques. CosmoDerma 2023;3:104.