

CosmoDerma





Letter to the Editor

Plica polonica – "tangled mesh of fiber optics" and "bulb pipette" dermoscopic appearance

Pradeep S. Nair¹, Cinderella Xson¹, T. Kabilan¹

¹Department of Dermatology and Venereology, Government T D Medical College, Alappuzha, Kerala, India.



*Corresponding author: Pradeep S. Nair, Department of Dermatology and Venereology, Government T D Medical College, Alappuzha, Kerala, India.

dvmchtvm@yahoo.co.in

Received: 25 August 2024 Accepted: 14 September 2024 Published: 17 October 2024

DOI 10.25259/CSDM_145_2024

Quick Response Code:



Dear Sir,

Plica polonica (PP), also known as plica neuropathica or "birds nest hair," was described by Le Page in 1884 in women with hysterical tendencies.[1] A similar entity was then described in women of certain Polish communities; hence, it is also referred to as "Polish Plait" or 'Vistula." It has also been observed in our Rishis as a part of religious custom. PP is a psycho-cutaneous disorder where the patient does not wash the hair leading to matting and scaling of the hair with twisted and entangled hair fibers cemented together by keratin, dirt, and exudates, ultimately forming firm bundles that cannot be combed. [1,2] Alternately vigorous hair care using harsh shampoos and hair cleansers on a daily basis is also known to lead to PP.[3] Chemotherapy, pancytopenia leading to cuticular damage, and systemic retinoid therapy are other rare causes reported in the literature. [4] The classical dermoscopic appearance is a "wrangled mesh of wires" appearance. Light microscopy shows longitudinal splits in the hair shaft, twisted hair shafts, keratin debris, and scales.

A 72-year-old male presented to our outpatient clinic with complaints of uncombable and matting of hair of 5 years duration. Seven years ago, his only daughter died under tragic circumstances, and due to profound depression, he seldom bathed and never washed his hair, nor trimmed his hair. Consequently, he noticed that the hairs were matted together and could not be combed. He had no systemic comorbidities. On examination, there was gross matting and fusion of hair shafts with scaling forming a firm bundle at the frontotemporal region and occipital region [Figure 1a and b]. The rest of the scalp was normal, and there was no seborrhea. Dermoscopic examination showed white translucent hair fibers tangled together resembling a "tangled mesh of fiber optics" [Figure 2a] and some hairs had a bulbous end resembling a "bulb pipette" [Figure 2b]. We made a diagnosis of PP.

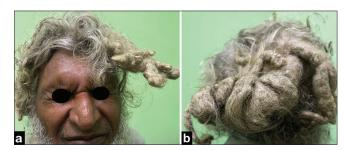

Figure 1: (a) Bundle of entangled hair at the frontotemporal region and (b) occipital region.

This is an open-access article distributed under the terms of the Creative Commons Attribution-Non Commercial-Share Alike 4.0 License, which allows others to remix, transform, and build upon the work non-commercially, as long as the author is credited and the new creations are licensed under the identical terms. ©2024 Published by Scientific Scholar on behalf of CosmoDerma



Figure 2: (a) Dermoscopy showing "tangled mesh of fiber optics," Polarizing ×30, (b) "Bulb pipette" appearance (arrows), Polarizing ×80.

There is no specific treatment for PP. Proper care of the hair, cutting the matted hair, and scalp cleansers may help. The other reported treatment modalities are using organic solvents to separate the hair fibers, gentle oiling of the hair, frequent trimming of the hair, and psychiatric consultation when required.[3,4] In our patient, dermoscopic examination of the hair demonstrated white, translucent hair fibers resembling the fibers of fiber optics and some hair shafts had a bulbous end resembling a bulb pipette. Hence, we are reporting a new appearance -"tangled mesh of fiber optics" and "bulb pipette," which has not been previously reported to the best of our knowledge.

Ethical approval

The Institutional Review Board approval is not required.

Declaration of patient consent

The authors certify that they have obtained all appropriate patient consent.

Financial support and sponsorship

Nil.

Conflicts of interest

There are no conflicts of interest.

Use of artificial intelligence (AI)-assisted technology for manuscript preparation

The authors confirm that there was no use of artificial intelligence (AI)-assisted technology for assisting in the writing or editing of the manuscript and no images were manipulated using AI.

REFERENCES

- Patel DR, Tandel JJ, Nair PA. Plica neuropathica: Bird's nest under dermatoscope. Int J Trichol 2022;14:109-11.
- Bhatia A, Kanish B, Chaudhary P. Plica neuropathica (polonica). A matter of faith. Int J Sci Stud 2014;2:912.
- Gupta LK, Balai M, Khare AK, Mittal A. Plica neuropathica. Indian Dermatol Online J 2015;6:310-1.
- Prasanth K, Aniket P, Malik K. Plica neuropathica: Different etiologies in two cases. Indian J Dermatol Venereol Leprol 2007;74:655-6.

How to cite this article: Nair PS, Xson C, Kabilan T. Plica polonica "tangled mesh of fiber optics" and "bulb pipette" dermoscopic appearance. CosmoDerma. 2024;4:129. doi: 10.25259/CSDM_145_2024