

# CosmoDerma



Visual Treats in Dermatology

# Skin-colored nodule on the forehead with telangiectasia

Pradeep S. Nair<sup>1</sup>

<sup>1</sup>Department of Dermatology and Venereology, Government Medical College, Thiruvananthapuram, Kerala, India.



## \*Corresponding author: Pradeep S. Nair, Department of Dermatology and Venereology, Government Medical College, Thiruvananthapuram, Kerala,

dvmchtvm@yahoo.co.in

Received: 25 February 2024 Accepted: 26 May 2024 Published: 20 June 2024

DOI 10.25259/CSDM\_29\_2024

**Quick Response Code:** 



A 68-year-old male presented with a nodule on the forehead of seven months' duration. The lesion first started as a skin-colored papule, was tender, and attained the present size within a span of seven months. There was no history of ulceration. On examination, there was a welldefined skin-colored nodule of  $2 \times 2.5$  cm on the forehead above the right eyebrow [Figure 1]. The surface showed telangiectasia, and the nodule was tender on palpation. There was no regional lymphadenopathy. Dermoscopy showed red areas with dilated blood vessels. An excision biopsy was done. Biopsy showed the dermis to be packed with tumor cells arranged in sheets and nests and tubular lumina filled with colloid material. High power showed two types of cells: Small cells with clear cytoplasm and tiny basophilic nuclei [Figure 2] and fusiform cells with basophilic cytoplasm [Figure 3], diagnostic of nodular hidradenoma (NH). The NA also known as clear cell hidradenoma is a benign tumor of eccrine differentiation. The tumor most commonly affects the head and neck region and is sometimes a painful tumor. The tumor cells express epithelial membrane antigen and carcinoembryonic antigen. Malignant transformation is rare but can be aggressive. The NH is known for frequent recurrences; hence, wide excision is advocated.[1]

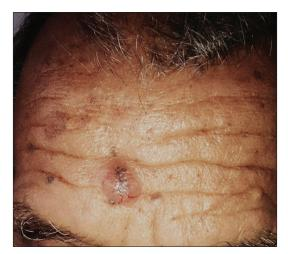

Figure 1: Well-defined skin colored nodule with telangiectasia on the forehead.

This is an open-access article distributed under the terms of the Creative Commons Attribution-Non Commercial-Share Alike 4.0 License, which allows others to remix, transform, and build upon the work non-commercially, as long as the author is credited and the new creations are licensed under the identical terms. ©2024 Published by Scientific Scholar on behalf of CosmoDerma

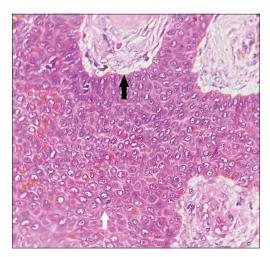

Figure 2: Small cells with clear cytoplasm and tiny basophilic nuclei (white arrow) and tubular lumina filled with colloid material (black arrow), H&E ×400.

#### Ethical approval

The Institutional Review Board approval is not required.

#### Declaration of patient consent

The authors certify that they have obtained all appropriate patient consent.

#### Financial support and sponsorship

Nil.

### **Conflicts of interest**

There are no conflicts of interest.

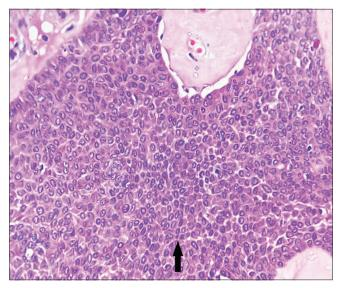

Figure 3: Fusiform cells with basophilic cytoplasm (arrow), H&E ×400.

#### Use of artificial intelligence (AI)-assisted technology for manuscript preparation

The authors confirm that there was no use of artificial intelligence (AI)-assisted technology for assisting in the writing or editing of the manuscript and no images were manipulated using AI.

#### **REFERENCES**

Bijou W, Laababsi R, Oukessou Y, Rouadi S, Abada R, Roubal M, et al. An unsual presentation of a nodular hidradenoma. A case report and review of the literature. Ann Med Surg (Lond) 2021;61:61-3.

How to cite this article: Nair PS. Skin-colored nodule on the forehead with telangiectasia. CosmoDerma. 2024;4:61. doi: 10.25259/CSDM\_29\_2024