CosmoDerma



Visual Treats in Dermatology Multiple familial trichoepithelioma

Sushma Laishram¹, Piyush Yadav¹

ScientificScholar[®]

Publisher of Scientific Journals

Knowledge is power

Department of Dermatology, Venereology and Leprosy, All India Institute of Medical Sciences, Rishikesh, Uttarakhand, India.



*Corresponding author: Sushma Laishram, Department of Dermatology, Venereology and Leprosy, All India Institute of Medical Sciences, Rishikesh, Uttarakhand, India.

l.sushma92@gmail.com

Received : 27 July 2022 Accepted : 24 August 2022 Published : 05 September 2022

DOI 10.25259/CSDM_74_2022

Quick Response Code:



A 25-year-old male presented with 12 years history of multiple firm, non-tender, shiny, skincolored papules, and nodules of varying sizes of 2–10 mm over face [Figure 1 a-c]. Similar history of skin-colored lesions over face was present in his mother and maternal uncle. Rest of cutaneous and systemic examinations was normal. Based on the clinical and histopathological findings [Figure 1d], a diagnosis of trichoepithelioma was made.

Trichoepithelioma is a rare benign adnexal tumor which presents as solitary non-familial or multiple familial forms, predominantly over the face. Although rare, it can be associated with other follicular or appendageal tumors. The differential diagnosis includes basal cell carcinoma, Brooke-Spiegler syndrome, and trichoblastoma.^[1]

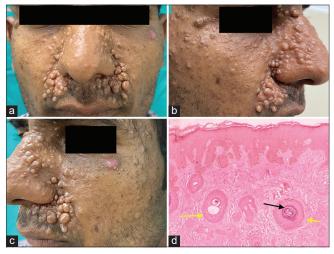

Figure 1: (a-c) Multiple trichoepitheliomas over face. (d) Histopathological examination showing multiple adnexal tumors (yellow arrow) comprised nests of basaloid cells and keratin cysts (black arrow) in the superficial dermis (H&E stain; ×20).

Declaration of patient consent

The authors certify that they have obtained all appropriate patient consent.

Financial support and sponsorship

Nil.

This is an open-access article distributed under the terms of the Creative Commons Attribution-Non Commercial-Share Alike 4.0 License, which allows others to remix, transform, and build upon the work non-commercially, as long as the author is credited and the new creations are licensed under the identical terms. ©2022 Published by Scientific Scholar on behalf of CosmoDerma

Conflicts of interest

There are no conflicts of interest.

REFERENCE

1. Dissanayaka DW, Dassanayaka DK, Jayasooriya PR. Clinical, histopathological, and management challenges of multiple

familial trichoepithelioma: A case report of a patient presenting with multiple facial papules. Case Rep Dent 2020;2020:5648647.

How to cite this article: Laishram S, Yadav P. Multiple familial trichoepithelioma. CosmoDerma 2022;2:68.