CosmoDerma



Focus Ultraviolet fluorescence dermoscopy in dermatology

Aravind Sivakumar¹, Kashish Arora¹, Sheetanshu Kumar¹

ScientificScholar[®]

Publisher of Scientific Journals

Knowledge is power

¹Department of Dermatology, Jawaharlal Institute of Post-graduate Medical Education and Research, Puducherry, India.



*Corresponding author: Sheetanshu Kumar,

Department of Dermatology, Jawaharlal Institute of Post-

graduate Medical Education

and Research, Puducherry,

kumar.sheetanshu@gmail.com

Received: 22 November 2024 Accepted: 04 December 2024 Published: 04 January 2025

10.25259/CSDM_198_2024

Quick Response Code:

India.

DOI

INTRODUCTION

Ultraviolet (UV) imaging, including Wood's lamp and UV photography, has long been used in dermatology.^[1] Modern dermatoscopes now incorporate real-time UV imaging with magnification. This article outlines the applications of UV fluorescence dermoscopy (UVFD) to assist residents and practicing dermatologists in its effective use, particularly for patients with skin of color.

PRINCIPLE

Dermoscopes equipped with UV sources, typically light-emitting diodes, illuminate the skin. The incident light undergoes scattering and absorption, while the remaining reflected UV light is filtered out by the UV filter. When the incident light interacts with chromophores, it excites them from a ground state to an excited state, leading to the emission of a photon as they return to the ground state. This emitted photon, which has a longer wavelength, appears as fluorescent visible light, a phenomenon known as the Stokes effect [Figure 1].

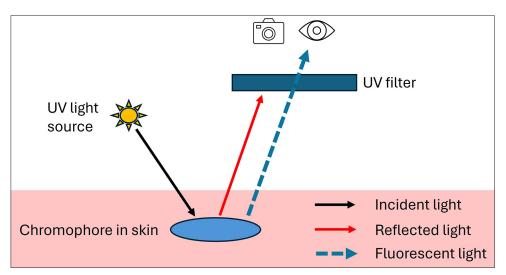

Figure 1: Principle of ultraviolet (UV) fluorescence dermoscopy.

This is an open-access article distributed under the terms of the Creative Commons Attribution-Non Commercial-Share Alike 4.0 License, which allows others to remix, transform, and build upon the work non-commercially, as long as the author is credited and the new creations are licensed under the identical terms. ©2025 Published by Scientific Scholar on behalf of CosmoDerma

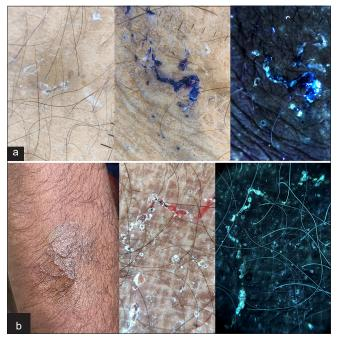

Figure 2: (a) Under Ultraviolet fluorescence dermoscopy (UVFD), scabies burrows appear as bright bluish serpiginous lesions (Dermlite DL5, ×10 magnification; Polarized and Ultraviolet [UV] mode). (b) The larval tracks of cutaneous larva migrans are more clearly visualized under UVFD (Dermlite DL5, ×10 magnification; Polarized and UV mode).

CLINICAL APPLICATIONS

The clinical applications of UVFD can be classified as follows,

Infectious dermatoses

- Scabies: Under UVFD, the burrows in the stratum corneum are highlighted (Scabies sign), appearing bluish-green due to the presence of exudates [Figure 2a].^[2] This technique can also reveal the mite at the end of the tunnel (Ball sign) and fecal pellets (Glittering tail sign).^[3,4]
- Cutaneous larva migrans: The larval tracks are more clearly visualized using UVFD [Figure 2b].
- Trichobacteriosis axillaris: UVFD reveals yellowishgreen concretions resulting from unknown chromophores present in bacterial concretions and sweat retention.^[5]
- Pitted keratolysis: UVFD accentuates the plantar pits, which appear coral red, accompanied by a parallel ridge pattern with coral red dots and clods in the eccrine and perieccrine regions.^[6]
- Pseudomonal infections: Greenish fluorescence observed in pseudomonal skin and nail infections under UVFD is attributed to the bacterial by-product pyoverdine.
- Pityrosporum folliculitis: Follicular bluish fluorescence

results from fungal enzyme production, hyperkeratosis, and inflammation, contrasting with truncal acne, which shows no fluorescence and presents as follicular blackouts (absent cutibacterial reddish fluorescence).^[7]

- Molluscum contagiosum: The umbilicated papules of molluscum become more pronounced with central whitish fluorescence under UVFD.^[8]
- Demodicosis: UVFD aids in identifying Demodex mites, which exhibit bright bluish fluorescence, likely due to ingested sebum.^[9]

Inflammatory dermatoses

- Psoriasis: Pinkish-red fluorescence is observed due to protoporphyrin IX [Figure 3a]. The intensity of this fluorescence correlates with disease severity, aiding in the monitoring of disease activity. In inverse psoriasis, peripapillary reddish fluorescence helps differentiate it from erythrasma.^[10,11]
- Lichen planus: No fluorescence is observed in lichen planus; however, poorly demarcated white lines corresponding to Wickham's striae can be seen [Figure 3b].^[12]
- Acne vulgaris: Comedonal lesions may exhibit orangishred fluorescence due to coproporphyrin III produced by *Cutibacterium acnes*. In inflammatory papulopustular lesions, this fluorescence is disrupted, resulting in follicular blackout areas [Figure 3c].^[12]
- Pityriasis rosea: Under UVFD, the peripheral collarette displays bright bluish fluorescence [Figure 3d].^[12]
- Eczema: Bluish or yellowish-green fluorescence may be observed due to bilirubin in exuded serum and crusting.^[12]
- Cutaneous collagenous vasculopathy: UVFD reveals thick linear vessels with alternating constrictions and dilations, described as the "sausage string appearance," corresponding to hyalinized vessel walls.^[13]

Pigmentary dermatoses

- Vitiligo: Under UVFD, vitiligo reveals bluish-white autofluorescence from the underlying dermal collagen, enhancing the visibility of lesion borders [Figure 4a]. Stable vitiligo typically exhibits defined borders with perifollicular depigmentation, while progressive vitiligo presents poorly defined borders with perifollicular repigmentation.^[14]
- Pityriasis versicolor: Greenish fluorescence, resulting from the fungal metabolite butyrolactone, is observed in pityriasis versicolor. This fluorescence may occur along skin creases, in perifollicular areas, and as single or double-edged scales [Figure 4b]. In achromic cases, follicular blackouts may occur due to the antibacterial effects of azelaic acid, and a darker rim surrounding

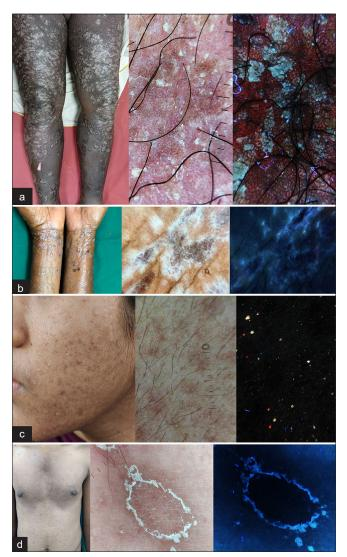

Figure 3: (a) Psoriasis vulgaris exhibits a pinkish-red fluorescence under Ultraviolet fluorescence dermoscopy (UVFD) (Dermlite DL5, ×10 magnification; Polarized and Ultraviolet [UV] mode). (b) Wickham's striae in lichen planus are visible under UVFD (Dermlite DL5, ×10 magnification; Polarized and UV mode). (c) In acne vulgaris, follicular reddish fluorescence (indicating cutibacterial colonization) manifests as follicular blackouts (Dermlite DL5, ×10 magnification; Polarized and UV mode). (d) The peripheral collarette of pityriasis rosea is observed under UVFD (Dermlite DL5, ×10 magnification; Polarized and UV mode).

hypopigmented macules, known as the "contrast halo sign," can also be present.^[15]

• Erythrasma: UVFD displays coral red fluorescence due to coproporphyrin III produced by *Corynebacterium* [Figure 4c]. This fluorescence can appear diffusely, in a polygonal distribution, or peripilar areas, aiding in the differentiation from candidal intertrigo (which shows

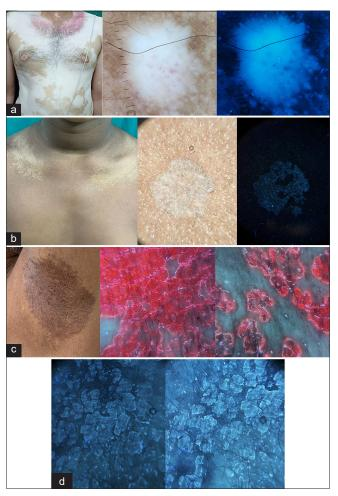

Figure 4: (a) The borders of lesions in vitiligo are better delineated under Ultraviolet fluorescence dermoscopy (UVFD) (Dermlite DL5, ×10 magnification; Polarized and Ultraviolet [UV] mode). (b) Tinea versicolor displays a greenish fluorescence under UVFD (Dermlite DL5, ×10 magnification; Polarized and UV mode). (c) Erythrasma is characterized by a coral red diffuse and perifollicular fluorescence (Dermlite DL5, ×10 magnification; UV mode). (d) Bluish chalky white fluorescence is seen in terra firmaforme dermatosis under UVFD (Dermlite DL5, ×10 magnification; UV mode).

no fluorescence) and pseudomonal intertrigo (which exhibits green fluorescence).^[5]

- Progressive macular hypomelanosis: Reddish folliculocentric fluorescence is evident under UVFD, helping to differentiate this condition from tinea versicolor and vitiligo.^[12]
- Terra firma-forme dermatosis: Bluish plaques with a mosaic distribution are observed under UVFD, assisting in distinguishing this condition from ichthyosis and acanthosis nigricans [Figure 4d].^[16]

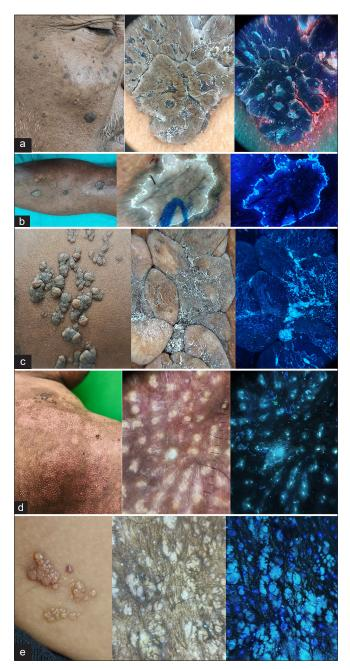

Figure 5: (a) Comedonal plugs and milia-like cysts in seborrheic keratosis are enhanced by Ultraviolet fluorescence dermoscopy (UVFD), often referred to as the Ultraviolet (UV) blink sign (Dermlite DL5, ×10 magnification; Polarized and UV mode). (b) The double-edged rim in porokeratosis (coronoid lamella) is visualized as bright bluish fluorescence under UVFD (Dermlite DL5, ×10 magnification; Polarized and UV mode). (c) Keratotic debris and comedonal plugging in nevus lipomatosus are more apparent under UVFD (Dermlite DL5, ×10 magnification; Polarized and UV mode). (d) Sebaceous hyperplasia is better visualized with UVFD, where sebum extrusion appears as yellowish or bluish fluorescent material (Dermlite DL5, ×10 magnification; Polarized and UV mode). (e) Bluish fluorescence observed in microcystic lymphatic malformation under UVFD (Dermlite DL5, ×10 magnification; Polarized and UV mode).

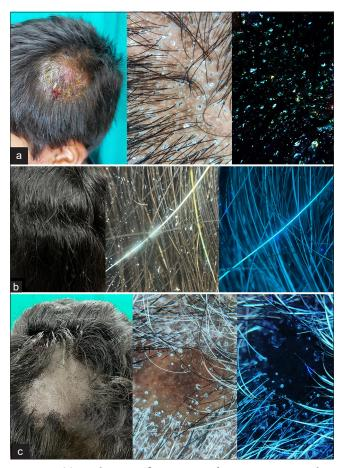

Figure 6: (a) Bright green fluorescence of tinea capitis is evident under Ultraviolet fluorescence dermoscopy (UVFD) (Dermlite DL5, $\times 10$ magnification; Polarized and Ultraviolet [UV] mode). (b) Premature canities is better visualized with UVFD (Dermlite DL5, $\times 10$ magnification; Polarized and UV mode). (c) In lichen planopilaris, the absence of normal follicular fluorescence indicates scarring alopecia (Dermlite DL5, $\times 10$ magnification; Polarized and UV mode).

Neoplastic and hyperplastic conditions

- Seborrheic keratosis: The comedo-like openings and milium-like cysts exhibit bright bluish-white fluorescence, known as the "UV blink sign" [Figure 5a].^[8]
- Porokeratosis: The annular single- or double-edged keratotic rim is highlighted under UVFD with bright bluish fluorescence [Figure 5b].^[12]
- Nevus lipomatosus: Comedonal plugs and keratotic debris are more clearly visualized as bright bluish fluorescence [Figure 5c].
- Sebaceous hyperplasia: This condition appears as a yellowish-green structure under UVFD, aiding in its differentiation from milia or adnexal tumors [Figure 5d].^[12]
- Neoplastic conditions: Glomus tumors display a "pink glow sign" under UVFD.^[17] Basal cell carcinoma may reveal multiple aggregated yellow globules with enhanced fluorescence, which helps distinguish it from

apocrine hidrocystomas that exhibit uniform translucent fluorescence.^[18]

• Lymphatic malformation: Small translucent lacunae are more distinctly observed as bluish-white translucent globules under UVFD [Figure 5e].

Hair disorders

- Tinea capitis: Bright greenish fluorescence is observed in tinea capitis caused by *Microsporum* species, attributed to the production of pteridine [Figure 6a].^[19]
- Premature canities: UVFD effectively assesses premature canities, leukotrichia, and poliosis, as these conditions appear brighter under UV light [Figure 6b].^[20]
- Scarring alopecia: Folliculocentric reddish fluorescence in a normal scalp resembles a "starry night sky pattern," indicating viable hair. The absence of this pattern signifies the destruction of follicular units, suggesting a poorer prognosis [Figure 6c].^[21,22]

Use in dermatosurgery

• Biopsy site identification: UVFD is a simple method for biopsy site identification as it appears darker compared to normal skin due to the presence of inflammation, neo-angiogenesis, and scarring.^[23]

The comparison of polarized and UVFD findings has been summarized in Tables 1-5.

Advantages and disadvantages of UV dermoscopy

- Advantages portability, ease of use, a combination of magnification with UV imaging which can be stored as electronic data in devices, no requirement of a dark room.^[12]
- Disadvantages Disparity in quality and characteristics of images due to the variability of UVFD devices, skin pigmentation, sun damage, exogenous applications,

Table	Table 1: Summary of Polarized and UVFD in infective conditions.				
S. No	Condition	Polarized dermoscopy	UVFD	Comments	
1.	Scabies	White tunnel with dark brown triangular structure at the end ("triangle sign"/"delta wing jet with contrail sign") ^[24]	Bluish-green fluorescence highlighting the tunnels (scabies sign) along with fluorescence mite (ball sign) and fecal pellets (Glittering tail sing)	Exudation due to the inflammation along with scaling leads to the fluorescence highlighting the burrows	
2.	Cutaneous Larva migrans	Red to pink to purple structureless area in a linear serpiginous and winding pattern, corresponding to the track created by the migration of the larva. ^[25]	Bluish fluorescence of the larval tracks seen better under UVFD	Superficial scaling along the serpiginous tunnels	
3.	Pitted keratolysis	Heterogeneous pitting with interruption of dermatoglyphics ^[26]	Presence of coral red clods along the eccrine and perieccrine regions	Production of corynebacterial coproporphyrins	
4.	Pseudomonal infections	Presence of greenish pigment in the nail plate (Green aurora sign) ^[27]	Greenish fluorescence of the nail plate	Production of pseudomonal pigment mainly pyoverdine and pyocyanin	
5.	Pityrosporum folliculitis	Follicular-based papules and pustules with perifollicular erythema and scaling with coiled, looped, and hypopigmented hairs ^[28]	Follicular-based bluish fluorescence	Follicular-based inflammation, hyperkeratosis, and fungal enzymes	
6.	Molluscum contagiosum	Polylobular, white-yellow, amorphous structure in the center with a surrounding crown of vessels ^[29]	More prominent umbilicated papules appearing as bluish fluorescence	Due to the presence of molluscum bodies in the central umbilication	
7.	Demodicosis	Follicular gelatinous threads or filaments (Demodex tails) along with dilated follicular openings with grayish-brown plugging and erythema (Demodex follicular openings) ^[30]	Demodex mites are seen as bright blue, fluorescent objects	Due to ingested sebum visualized through the translucent mite body	
UVFD:	Ultraviolet fluorescenc	e dermoscopy			

S. No	Condition	Polarized dermoscopy	UVFD	Comments
1.	Psoriasis	Regularly arranged dotted vessels along with whitish scales over a light red background ^[31]	Pinkish-red uniform fluorescence	Presence of entrapped protoporphyrin on the scales
2.	Lichen planus	Presence of Wickham striae over a violaceous background with red dots and capillaries ^[32]	Poorly demarcated white lines	Correspond to Wickams striae
3.	Acne vulgaris	Dilated central pore with brownish yellow plugging (comedones) along with erythematous round area (papules) and whitish yellowish structures (pustules) ^[33]	Orange-red fluorescence of the comedonal plug, follicular blackouts in papulopustular inflammatory lesions	Production of coproporphyrin II by <i>Cutibacterium acnes</i>
4.	Pityriasis Rosea	Peripheral collarette scaling, central scale with peripheral dotted vessels in a patchy distribution. There is the presence of brown globules and central yellow with a peripheral red background ^[34]	Bright bluish collarette of scaling noted	Collarette of Scales that reflect visible light
5.	Eczema	Dotted vessels arranged in random or clusters along with yellowish scales and serocrusts, hemorrhages ^[35]	Bluish/yellow-green fluorescence	Due to exuded bilirubin along with serocrusts
6.	Cutaneous collagenous vasculopathy	Thick linear serpentine vessels with alternate constrictions and dilatations of reticular/ polygonal arrangement ^[13]	Thick serpentine vessels with sausage string appearance along with darker perivascular structureless area	Higher absorption of UV spectrum by the hemoglobin

UV: Ultraviolet, UVFD: Ultraviolet fluorescence dermoscopy

Table	3: Summary of Polari	zed and ultraviolet fluorescence dermoscopy in	pigmentary dermatoses.	
S. No	Condition	Polarized dermoscopy	Ultraviolet fluorescent dermoscopy	Comments
1.	Vitiligo	In stable vitiligo, there can be perifollicular depigmentation, perilesional/marginal repigmentation, and perilesional erythema, whereas in unstable vitiligo, there is perifollicular pigmentation, reduced pigment network, trichrome pattern, starburst pattern, comet tail sign, micro Koebnerization, micro satellites, leukotrichia ^[36]	The bluish-white fluorescence makes the borders more apparent	Due to autofluorescence from the underlying dermal collagen due to the absence of melanocytes
2.	Pityriasis versicolor	Shows non-uniform pigmentation with perilesional hyperpigmentation. Scaling can be patchy, diffuse, peripheral, perifollicular, and along the furrows ^[37]	Greenish fluorescence of the scales seen, follicular blackouts in achromic pityriasis versicolor	Fungal production of pityralactone Interrupted cutibacterial reddish fluorescence due to the antibacterial activity of azelaic acid
3.	Erythrasma	Hyperpigmentation along the skin folds ^[5]	Coral red fluorescence along the scaling	Production of coproporphyrin III by corynebacteria
4.	Terra firma-forme dermatosis	Polygonal brown scales and clods arranged in a mosaic pattern ^[38]	Bluish plaques in a mosaic distribution	Reflection of visible light from the mosaic scales
5.	Progressive macular hypomelanosis	Diffuse/focal whitish areas with subtle broken reticular network With fine whitish scales ^[39]	Reddish folliculocentric fluorescence	Follicular presence of coproporphyrin III

S.No	Condition	Polarized dermoscopy	UVFD	Comments
1.	Seborrheic keratoses	Comedo-like openings, Cerebriform appearance, Milia-like cysts, Fingerprint- like structures, hairpin blood vessels, moth-eaten borders ^[40]	Enhanced bluish fluorescence of the comedo-like openings and milia-like cysts	Referred to as the "UV blink sign"
2.	Porokeratosis	Central pale homogenous structureless area with a peripheral double marginated/ tram track border ^[41]	Bright bluish keratotic rim highlighted in UVFD	Double-edged scale reflecting visible light
3.	Nevus lipomatosus	Cerebriform pattern, with a honeycomb pigment network, and yellowish structureless areas ^[42]	Bright bluish fluorescence from keratotic debris and comedonal plugs	Bluish fluorescence from keratin
4.	Basal cell carcinoma	Maple leaf-like areas, blue-white veils, telangiectasia, arborizing vessels, spoke wheel areas, areas of ulceration, and, MAY globules ^[43,44]	Multiple aggregated globules in BCC reveal bright white fluorescence in UVFD	Microcalcification showing enhanced fluorescence
5.	Sebaceous hyperplasia	Multiple yellow/white nodules with branching linear vessels (crown vessels) ^[45]	Yellowish-green fluorescence of the sebaceous glands	Exuded sebum appears as yellow fluorescent structures
5.	Lymphatic malformation	Multiple white or yellowish lacunae with surrounding pale septa and a few with hypopyon ^[46]	Bright bluish fluorescence of lacunae	The translucent lymph spaces reflect blue visible light

S. No	No Condition Polarized dermoscopy UVFD Comments				
5. INO	Condition	Polarized dermoscopy	UVFD	Comments	
1.	Premature canities	No specific dermoscopic features	Better seen as whitish fluorescence in UVFD	Absence of melanin in the hair shafts	
2.	Tinea capitis	Broken hairs, zig-zag hairs, comma hairs, corkscrew hairs, and more code hairs ^[47]	Bright green fluorescence of the hair shafts especially vellus hair involvement	Production of pteridine by Microsporum species	
3.	Scarring alopecia (lichen plano pilaris)	Presence of structureless areas (absent follicular openings), perifollicular erythema and scaling, and perifollicular whitish-grey scaling ^[48]	Absent follicular reddish fluorescence (follicular blackouts)	Destruction of viable hair follicles thereby colonizing cutibacteria producing the reddish fluorescence is lost	

uneven surfaces, applied pressure while using UVFD, and improper patient preparation.^[12]

CONCLUSION

UVFD is an invaluable tool for dermatologists, especially in diagnosing dermatoses in patients with skin of color. A thorough understanding of its methods and principles is essential for accurate diagnosis.

Ethical approval

Institutional Review Board approval is not required.

Declaration of patient consent

The authors certify that they have obtained all appropriate patient consent.

Financial support and sponsorship

Nil.

Conflicts of interest

There are no conflicts of interest.

Use of artificial intelligence (AI)-assisted technology for manuscript preparation

The authors confirm that there was no use of artificial intelligence (AI)-assisted technology for assisting in the writing or editing of the manuscript and no images were manipulated using AI.

REFERENCES

- Mojeski JA, Almashali M, Jowdy P, Fitzgerald ME, Brady KL, Zeitouni NC, *et al.* Ultraviolet imaging in dermatology. Photodiagnosis Photodyn Ther 2020;30:101743.
- Yürekli A, Can İ, Oğuz M. Using ultraviolet light in diagnosing scabies: Scabies' Sign via Wood's Lamp. J Am Acad Dermatol 2023;89:e195-6.
- 3. Yürekli A. A new sign with UV dermoscope in the diagnosis of scabies: Ball sign. Skin Res Technol 2023;29:e13336.
- 4. Fujimoto M, Sakai H, Watanabe R, Fujimoto M. Glittering trail: Feces of scabies indicated by high-power-field dermatoscopy using UV-A light. J Am Acad Dermatol 2024;90:e17-8.
- 5. Hanumanthaiah V, Singh A, Madke B, Gupta S. Role of dermatoscopy and the use of ultraviolet-induced fluorescence dermatoscopy in the diagnosis of erythrasma and other skin infections. BMJ Case Rep 2024;17:e258821.
- 6. Pietkiewicz P, Navarrete-Dechent C, Salwowska N, Cantisani C, Goldust M, Errichetti E. Ultraviolet-induced fluorescence dermatoscopy reveals fluorescent clues in pitted keratolysis. Dermatol Pract Concept 2023;13:e2023242
- Silva AM, Michalany AO, de Sá Menezes Carvalho G. UV dermoscopy for the diagnosis of pityrosporum folliculitis. Dermatol Pract Concept 2024;14:e2024092.
- 8. Kaliyadan F, Jayasree P, Ashique KT. Ultraviolet reflectance dermoscopy. Indian J Dermatol Venereol Leprol 2024;90:838-41.
- 9. Singh N, Yang H, Pradhan S, Ran X, Ran Y. Image gallery: Wandering demodex mite *in vivo* under ultraviolet dermoscopy of rosacea. Br J Dermatol 2020;182:e2.
- Xie Y, Zheng Y, Yuan M, Zhang Z, Yang C, Li J. Specific features of psoriasis vulgaris under the ultraviolet dermoscopy. Photodiagnosis Photodyn Ther 2022;40:103100.
- 11. Pietkiewicz P, Navarrete-Dechent C, Mayisoğlu H, Jolly G, Kutlu Ö, Errichetti E. Pink-red fluorescence observed in ultraviolet-induced fluorescence dermoscopy of psoriatic plaques. Dermatol Pract Concept 2023;13:e2023243.
- 12. Pietkiewicz P, Navarrete-Dechent C, Togawa Y, Szlązak P, Salwowska N, Marghoob AA, *et al.* Applications of ultraviolet and sub-ultraviolet dermatoscopy in neoplastic and non-neoplastic dermatoses: A systematic review. Dermatol Ther (Heidelb) 2024;14:361-90.
- 13. Pietkiewicz P, Adhikari A, Kowalska K, Malińska A, Bowszyc-Dmochowska M. Could conventional, ultraviolet-induced fluorescence and sub-ultraviolet reflectance dermatoscopy assist the diagnosis of cutaneous collagenous vasculopathy? A case report. Dermatol Pract Concept 2024;14:e2024077.
- 14. Yuan M, Xie Y, Zheng Y, Zhang Z, Yang C, Li J. Novel ultraviolet-dermoscopy: Early diagnosis and activity evaluation of vitiligo. Skin Res Technol 2023;29:e13249.
- 15. Łabędź N, Navarrete-Dechent C, Kubisiak-Rzepczyk H,

Bowszyc-Dmochowska M, Pogorzelska-Antkowiak A, Pietkiewicz P. Pityriasis versicolor-a narrative review on the diagnosis and management. Life (Basel) 2023;13:2097.

- Korecka K, Słomiak-Wąsik A, Dańczak-Pazdrowska A, Żaba R, Polańska A. Terra firma-forme dermatosis displays bright blue plaques in ultraviolet-induced fluorescence dermatoscopy. Australas J Dermatol 2024;65:393-5.
- 17. Thatte SS, Chikhalkar SB, Khopkar US. "Pink glow": A new sign for the diagnosis of glomus tumor on ultraviolet light dermoscopy. Indian Dermatol Online J 2015;6:S21-3.
- Navarrete-Dechent C, Pietkiewicz P, Astronave G, Marghoob NG, Dusza SW, Lorenzoni J, *et al.* The role of ultraviolet-induced fluorescence dermatoscopy for the detection of multiple aggregated yellow-white globules in basal cell carcinoma. J Am Acad Dermatol 2024;91:1250-2.
- 19. Tang J, Ran Y. Polarized and ultraviolet dermoscopy for the diagnosis of dermatophytosis of vellus hair. Indian J Dermatol Venereol Leprol 2020;86:607.
- 20. Kaliyadan F, Jayasree P, Ashique KT. Looking for a grey needle in a 'hair' stack! Using a Wood's lamp for evaluating canities. Indian J Dermatol Venereol Leprol 2023;89:636-7.
- 21. Li X, Zhou C. Ultraviolet-induced fluorescence dermoscopy aids in distinguishing scarring and nonscarring alopecia: Enhancing identification of hair follicle openings: The potential of ultraviolet-induced fluorescence dermoscopy in hair loss diagnosis. J Am Acad Dermatol 2024;91:e1-2.
- 22. Rodrigues-Barata AR, Moreno-Arrones OM, Corralo DS, Galvan SV. The "Starry Night Sky Sign" using ultraviolet-lightenhanced trichoscopy: A new sign that may predict efficacy of treatment in frontal fibrosing alopecia. Int J Trichology 2018;10:241-3.
- 23. Navarrete-Dechent C, Pietkiewicz P, Dusza SW, Andreani S, Nehal KS, Rossi AM, *et al.* Ultraviolet-induced fluorescent dermoscopy for biopsy site identification prior to dermatologic surgery: A retrospective study. J Am Acad Dermatol 2023;89:841-3.
- 24. Fox G. Diagnosis of scabies by dermoscopy. Case Rep 2009;2009:bcr0620080279.
- 25. Rather S, Aslam A, Younus F. Dermoscopy before and after treatment of cutaneous larva migrans: Through the dermoscope. Indian Dermatol Online J 2022;13:690-4.
- 26. Lockwood LL, Gehrke S, Navarini AA. Dermoscopy of pitted keratolysis. Case Rep Dermatol 2010;2:146-8.
- 27. Dominguez-Santas M, Diaz-Guimaraens B, Jimenez-Cauhe J, Suarez-Valle A. Dermoscopy of green nail syndrome: The "green aurora sign". Dermatol Pract Concept 2021;11:e2021093.
- 28. Jakhar D, Kaur I, Chaudhary R. Dermoscopy of pityrosporum folliculitis. J Am Acad Dermatol 2019;80:e43-4.
- 29. Morales A, Puig S, Malvehy J, Zaballos P. Dermoscopy of molluscum contagiosum. Arch Dermatol 2005;141:1644.
- 30. Friedman P, Sabban EC, Cabo H. Usefulness of dermoscopy in the diagnosis and monitoring treatment of demodicidosis. Dermatol Pract Concept 2017;7:35-8.
- 31. Wu Y, Sun L. Clinical value of dermoscopy in psoriasis. J Cosmet Dermatol 2024;23:370-81.
- 32. Litaiem N, Mansour Y, Jones M, Zeglaoui F. Dermoscopic signs of lichen planus. BMJ Case Rep 2016;2016:bcr2015213923.
- 33. Lacarrubba F, Ardigò M, Di Stefani A, Verzì AE, Micali G.

Dermatoscopy and reflectance confocal microscopy correlations in nonmelanocytic disorders. Dermatol Clin 2018;36:487-501.

- Vasisht S, Kansal NK. Dermoscopic features of pityriasis rosea. BMJ Case Rep 2023;16:e256304.
- 35. Errichetti E. Dermoscopy of inflammatory dermatoses (inflammoscopy): An up-to-date overview. Dermatol Pract Concept 2019;9:169-80.
- Godínez-Chaparro JA, Roldán-Marín R, Vidaurri-de la Cruz H, Soto-Mota LA, Férez K. Dermatoscopic patterns in vitiligo. Dermatol Pract Concept 2023;13:e2023197.
- 37. Mathur M, Acharya P, Karki A, Kc N, Shah J. Dermoscopic pattern of pityriasis versicolor. Clin Cosmet Investig Dermatol 2019;12:303-9.
- Stiube A, Jenni D, Wiederkehr L, Anzengruber F, Nobbe S. Terra firme-forme dermatosis diagnostic sign and treatment: A case report. Case Rep Dermatol 2019;11:108-12.
- 39. Bhat YJ, Khare S, Nabi N. Dermoscopy of disorders of hypopigmentation. Pigment Int 2022;9:4.
- 40. Rajesh G, Thappa DM, Jaisankar TJ, Chandrashekar L. Spectrum of seborrheic keratoses in South Indians: A clinical and dermoscopic study. Indian J Dermatol Venereol Leprol 2011;77:483-8.
- 41. Jha AK, Sonthalia S, Lallas A. Dermoscopy of porokeratosis of mibelli. Indian Dermatol Online J 2017;8:304-5.
- 42. Vinay K, Sawatkar GU, Saikia UN, Kumaran MS. Dermatoscopic evaluation of three cases of nevus lipomatosus

cutaneous superficialis. Indian J Dermatol Venereol Leprol 2017;83:383-6.

- 43. Behera B, Kumari R, Thappa DM, Gochhait D, Srinivas BH, Ayyanar P. Dermoscopic features of basal cell carcinoma in skin of color: A retrospective cross-sectional study from Puducherry, South India. Indian J Dermatol Venereol Leprol 2023;89:254-60.
- 44. Pagnoni A, Giroud S, Koulouri A, Hohl D, Gaide O. White globules in basal cell carcinoma: A dermoscopic sign with preoperative implications. Dermatol Pract Concept 2021;11:e2021103.
- 45. Zaballos P, Ara M, Puig S, Malvehy J. Dermoscopy of sebaceous hyperplasia. Arch Dermatol 2005;141:808.
- Jha AK, Lallas A, Sonthalia S. Dermoscopy of cutaneous lymphangioma circumscriptum. Dermatol Pract Concept 2017;7:37-8.
- 47. Elghblawi E. Tinea capitis in children and trichoscopic Criteria. Int J Trichology 2017;9:47-9.
- Friedman P, Sabban EC, Marcucci C, Peralta R, Cabo H. Dermoscopic findings in different clinical variants of lichen planus. Is dermoscopy useful? Dermatol Pract Concept 2015;5:51-5.

How to cite this article: Sivakumar A, Arora K, Kumar S. Ultraviolet fluorescence dermoscopy in dermatology. CosmoDerma. 2025;5:4. doi: 10.25259/CSDM_198_2024