



Innovations

CosmoDerma



A customized hypodermic needle for superficial dermabrasion and curettage of tiny skin lesions

Muhammed Mukhtar¹, Nadia Mukhtar¹

¹Department of Dermatology, Mukhtar Skin Centre, Katihar Medical College Road, Katihar, Bihar, India.



*Corresponding author: Muhammed Mukhtar, Department of Dermatology, Mukhtar Skin Centre, Katihar - 854 105, Bihar, India.

drmmukhtar20@gmail.com

Received : 24 December 2022 Accepted : 03 January 2023 Published : 12 January 2023

DOI 10.25259/CSDM_176_2022

Videos available online at https://doi.org/10.25259/ CSDM_176_2022

Quick Response Code:



PROBLEM

Dermabrasion is performed with help of dermabraders for removing the superficial (epidermal and dermoepidermal) skin lesions. However, due to their size, they are not suitable for dermabrasion of small skin lesions such as residual vitiligo patches before grafting, freckles, seborrheic keratosis, dermatosis papulosa nigra (DPN), milia, and warts. CO_2 laser is a good option for these smaller lesions, but its availability is limited. Focal dermabrasion with bevel part of a hypodermic needle is a good option, but it requires dexterity to avoid prick injury.^[1,2]

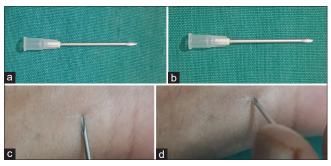

Figure 1: (a-d). The Customized hypodermic needle (18G) for dermabrasion and curettage.

This is an open-access article distributed under the terms of the Creative Commons Attribution-Non Commercial-Share Alike 4.0 License, which allows others to remix, transform, and build upon the work non-commercially, as long as the author is credited and the new creations are licensed under the identical terms. ©2023 Published by Scientific Scholar on behalf of CosmoDerma

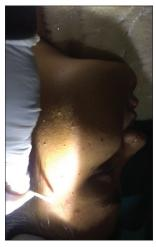

Video 1: DPN lesions are being curetted with a customized hypodermic needle.

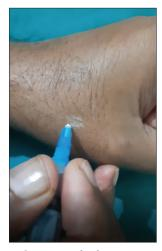

Video 2: A broken or cut needle (21-23G) with its hub can be used for focal curettage and dermabrasion.

SOLUTION

To solve the problem of dermabrasion of tiny skin lesion, we took a readily available cost-effective and aseptic disposable hypodermic needle (16/18G). The tip of the needle is cut or broken. The lateral edge of the bevel part is used for dermabrasion and blunt tip for focal dermabrasion and curettage [Figure 1a-d and Video 1]. Firm strokes are given on stretched skin from two directions at right angle. Thus, the customized needle can be useful for dermabrading as well as curettage of tiny skin lesions if needed. However, the blunt tip of the needle should be made curved for easier curettage. In place of customized needle, a broken or cut needle (21-23G) with its hub can be used for the same purposes [Video 2].

Declaration of patient consent

Patient's consent not required as patients identity is not disclosed or compromised.

Financial support and sponsorship

Nil.

Conflicts of interest

There are no conflicts of interest.

REFERENCES

- 1. Gupta S, Gupta S, Kumar A. The hypodermic needle as a dermabrading device for recipient area preparation for skin grafting in vitiligo. J Am Acad Dermatol 2015;72:e105-6.
- 2. Camirand A, Doucet J. Needle dermabrasion. Aesthetic Plast Surg 1997;21:48-51.

How to cite this article: Mukhtar M, Mukhtar N. A customized hypodermic needle for superficial dermabrasion and curettage of tiny skin lesions. CosmoDerma 2023;3:10.