

CosmoDerma





Images/Instrument in Dermatology/Dermatosurgery

Classical dermoscopy of porokeratosis

Revathi Selvaraj¹, Kanmani Indra Couppoussamy¹, Logamoorthy Ramamoorthy¹

¹Department of Dermatology, JIPMER, Puducherry, India.



*Corresponding author: Kanmani Indra Couppoussamy, Department of Dermatology, JIPMER, Puducherry, India.

kanzfelicz@gmail.com

Received: 09 January 2023 Accepted: 08 February 2023 Published: 16 February 2023

10.25259/CSDM_12_2023

Quick Response Code:



A 55-year-old male presented to the dermatology department with itchy blackish-raised lesions over the trunk and extremities for 2 months [Figure 1a]. On examination, the patient had multiple well-defined annular hyperpigmented plaques with peripherally raised thread-like hyperkeratotic borders over the back, trunk, and extremities [Figure 1b and c]. Dermoscopy (×26 magnification, polarized, both contact and non-contact using dino-lite edge) showed central brownish discoloration surrounded by white tracks with a prominent pigmented peripheral ridge [Figure 2a and b]. Based on clinical examination and dermoscopy, patient was diagnosed with porokeratosis. The patient was treated with a topical retinoid and the lesions resolved.

Porokeratosis is a clonal keratinizing disorder with etiopathogenesis being doubtful and characteristic histopathology of cornoid lamella. Its response to treatment is also variable. It predominantly affects eccrine ostia with abnormality in the mevalonate kinase pathway, which is involved in cholesterol and steroid biosynthesis. It is known for its characteristic clinical manifestation of a prominent peripheral thread-like border, with histopathology showing cornoid lamella. Cornoid lamella is a tightly packed thin column of parakeratotic cells with a zone of focal hypogranulosis below it. Dermoscopy reveals central brownish discoloration with bluish-gray dots and a peripheral "white track." After polyvinylpyrrolidone-iodine application, iodine absorption by the cornoid lamella makes the ridge and rim more prominent. Certain variants have malignant transformation.^[1]

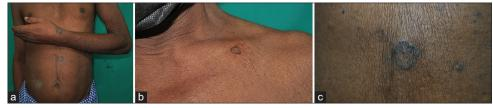

Figure 1: (a) Multiple annular hyperpigmented plaques present over the dorsum of the left hand and upper abdomen. (b) Well-defined annular hyperpigmented plaque with peripheral raised thread-like hyperkeratotic border present over the left clavicular area. (c) Well-defined annular hyperpigmented plaque with prominent border present over the abdomen (Closer view).

This is an open-access article distributed under the terms of the Creative Commons Attribution-Non Commercial-Share Alike 4.0 License, which allows others to remix, transform, and build upon the work non-commercially, as long as the author is credited and the new creations are licensed under the identical terms. ©2023 Published by Scientific Scholar on behalf of CosmoDerma

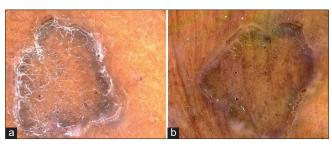

Figure 2: (a) Dermoscopy revealed central brownish discoloration surrounded by white tracks with a more prominent peripheral ridge (Non-contact, Polarized, ×26 magnification using dino-lite edge). (b) Dermoscopy revealed central brownish discoloration surrounded by white tracks with a more prominent pigmented peripheral ridge (Contact, Polarized ×26 magnification using dino-lite edge).

Declaration of patient consent

The authors certify that they have obtained all appropriate patient consent.

Financial support and sponsorship

Nil.

Conflicts of interest

There are no conflicts of interest.

REFERENCE

Das A, Vasudevan B, Talwar A. Porokeratosis: An enigma beginning to unravel. Indian J Dermatol Venereol Leprol 2022;88:291-9.

How to cite this article: Selvaraj R, Couppoussamy KI, Ramamoorthy L. Classical dermoscopy of porokeratosis. CosmoDerma 2023;3:35.