CosmoDerma



Visual Treats in Dermatology Blaschkoid lichen planus

ScientificScholar[®]

Publisher of Scientific Journals

Knowledge is power

Mohd Shurjeel Ul Islam¹, Kurat Sajad¹, Mir Umar Farooq², Najam U. Saqib¹

Departments of ¹Dermatology, Venereology, and Leprosy and ²Pathology, Government Medical College, Srinagar, Jammu and Kashmir, India.



*Corresponding author: Dr. Kurat Sajad, Department of Dermatology, Venereology and Leprosy, Government Medical College, Srinagar, Jammu and Kashmir, India.

drkuratsajad@gmail.com

Received: 10 October 2024 Accepted: 23 October 2024 Published: 11 December 2024

DOI 10.25259/CSDM_172_2024

Quick Response Code:



A 28-year-old male student with no comorbidities presented to the dermatology outpatient department with the complaint of pruritic eruptions for the past 4 months over the right arm and extending over the chest. Negative history included no history of travel, recent immunizations, herpes infections, or any significant medication history. On examination, a linear plaque extended

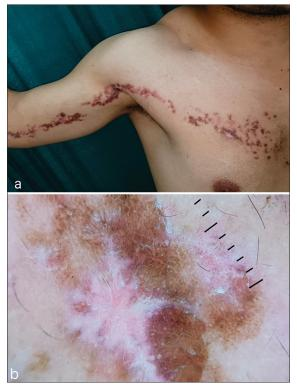

Figure 1: (a) A linear violaceous to brownish plaque with few discrete papules in a blaschkoid pattern extending from the right side of the anterior aspect of the chest to the right arm with an erythematous background and overlying whitish scaling at a few places. (b) Dermoscopic examination showing reticulate whitish structures, white scales and dotted vessels (DL4,10X).

This is an open-access article distributed under the terms of the Creative Commons Attribution-Non Commercial-Share Alike 4.0 License, which allows others to remix, transform, and build upon the work non-commercially, as long as the author is credited and the new creations are licensed under the identical terms. ©2024 Published by Scientific Scholar on behalf of CosmoDerma

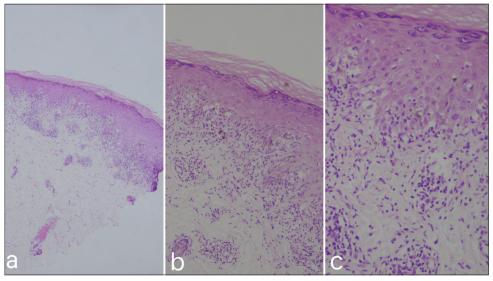

Figure 2: HPE showing (a and b) hyperorthokeratosis, focal hypergranulosis, focal epidermal hyperplasia, vacuolar degeneration of the basal layer, lymphocytic infiltrate at dermo-epidermal junction, and dermal melanophages (×4, ×10, H&E), (c) lymphocytic infiltrate at dermo-epidermal junction, and dermal melanophages (×40, H&E). H&E: Hematoxylin and eosin, HPE: Histopathological examination..

from the anterior aspect of the chest, the anterior aspect of the right arm, and the mid-forearm. It was violaceous to brownish with an erythematous background and a few discrete papules in the peripheral surroundings. White scaling was also present over the plaque [Figure 1a]. No oral involvement was present. Dermoscopic examination revealed reticulate whitish structures, white scales, and dotted vessels [Figure 1b]. The patient was subjected to an incisional biopsy, which revealed hyper orthokeratosis, focal hypergranulosis, focal epidermal hyperplasia, vacuolar degeneration of the basal layer, lymphocytic infiltrate at dermo-epidermal junction, and dermal melanophages, which were suggestive of lichen planus (LP) [Figure 2a-c].

Blaschkoid LP (syn. linear LP, Blaschko linear LP, and Blaschkoid LP.) is an inflammatory dermatosis comprising only 0.24–0.62% of all cases of LP. It presents as pruritic papules and plaques in a linear pattern following the lines of Blaschko. The suggested mechanism behind this variant is postzygotic mosaic alteration, which leads to a loss of heterozygosity and subsequently leads to the formation of keratinocyte clones, most notorious for developing LP on exposure to triggers. Close differential includes lichen striatus, which predominantly occurs in adolescents. It usually presents as an asymptomatic linear papule/plaque arranged in a blaschkoid pattern with slight scaling mainly involving the proximal part of limbs, and it has a spontaneous resolution over 3–6 months.^[1,2]

Ethical approval

Institutional Review Board approval is not required.

Declaration of patient consent

The authors certify that they have obtained all appropriate patient consent.

Financial support and sponsorship

Nil.

Conflicts of interest

There are no conflicts of interest.

Use of artificial intelligence (AI)-assisted technology for manuscript preparation

The authors confirm that there was no use of artificial intelligence (AI)-assisted technology for assisting in the writing or editing of the manuscript and no images were manipulated using AI.

REFERENCES

- 1. Criscito MC, Brinster NK, Skopicki DL, Seidenberg R, Cohen JM. Blaschkoid lichen planus: Throwing a "curve" in the nomenclature of linear lichen planus. JAAD Case Rep 2020;6:237-9.
- 2. Kumavat S. Unilateral blaschkoid lichen planus. Indian Dermatol Online J 2019;10:606-7.

How to cite this article: Ul Islam M, Sajad K, Farooq M, Saqib N. Blaschkoid lichen planus. CosmoDerma. 2024;4:145. doi: 10.25259/CSDM_172_2024