

# CosmoDerma





**Innovations** 

# A novel use of table salt and wheat flour dough for treating pseudopyogenic granuloma

Muhammed Mukhtar<sup>1</sup>, Maria Mukhtar<sup>1</sup>

<sup>1</sup>Department of Dermatology, Mukhtar Skin Centre, Katihar, Bihar, India.



## \*Corresponding author:

Muhammed Mukhtar, Department of Dermatology, Mukhtar Skin Centre, Katihar, Bihar, India.

drmmukhtar20@gmail.com

Received: 16 June 2024 Accepted: 10 July 2024 Published: 09 August 2024

DOI 10.25259/CSDM\_97\_2024

Quick Response Code:



#### **PROBLEM**

Ingrown toenails are commonly accompanied by pseudopyogenic granulomas, which necessitate surgical intervention. However, the granuloma often persists and requires treatment with radiofrequency, cryotherapy, and a caustic agent. These facilities are not practical in remote area clinics, especially in weekly to monthly satellite clinics.

#### **SOLUTION**

To treat this granuloma, we used table salt as an antimicrobial, dehydrating, and sclerosing agent, which is widely available in most homes. Wheat flour dough is especially sticky and elastic due to the presence of gluten protein. When flour is mixed with water, the gluten absorbs the

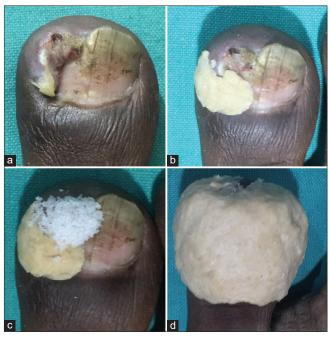

Figure 1: (a-d) The different stages of the procedure of table salt and wheat flour dough application over pyogenic granuloma.

This is an open-access article distributed under the terms of the Creative Commons Attribution-Non Commercial-Share Alike 4.0 License, which allows others to remix, transform, and build upon the work non-commercially, as long as the author is credited and the new creations are licensed under the identical terms. ©2024 Published by Scientific Scholar on behalf of CosmoDerma

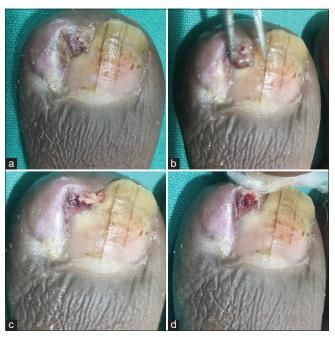

Figure 2: (a-d) The different stages of granuloma: Faded, shrunken, and easily removed with forceps and gauze piece after one week.

liquid and produces a continuous sticky elastic network. It is prepared by mixing a small amount of flour with a small amount of hot water to moisten it as needed. Making it in hot water necessitates some aseptic procedures. Under aseptic preparation, a pinch of the salt is put over the granuloma's lesion, and the site is sealed with flour dough [Figure 1]. After this, this patient is followed up weekly, and the dressing is changed. After one week, the lesion faded and was easily removed with forceps, which was resolved within 3-4 weeks [Figure 2]. Thus, table salt is a good and cost-effective option to treat pseudopyogenic granuloma. This technique can be used to treat pyogenic granulomas on different parts of body. It does not require any further dressing. It must be

protected from water, especially the hands and feet, until it has dried. Flour dough has been used to treat minor burns. Furthermore, placing table salt and covering it with a general dressing is ineffective since the salt must be protected from water or excessive moisture. When the salt comes into contact with more water or moisture, the hypertonic solution leaks out, rendering it ineffective and necessitating frequent application. To retain its hypertonicity and antibacterial properties over time, it should be gradually dissolved.

### Ethical approval

The Institutional Review Board approval is not required.

#### Declaration of patient consent

The authors certify that they have obtained all appropriate patient consent.

## Financial support and sponsorship

Nil.

#### **Conflicts of interest**

There are no conflicts of interest.

# Use of artificial intelligence (AI)-assisted technology for manuscript preparation

The authors confirm that there was no use of artificial intelligence (AI)-assisted technology for assisting in the writing or editing of the manuscript and no images were manipulated using AI.

How to cite this article: Mukhtar M, Mukhtar M. A novel use of table salt and wheat flour dough for treating pseudopyogenic granuloma. CosmoDerma. 2024;4:92. doi: 10.25259/CSDM\_97\_2024