

CosmoDerma





Letter to the Editor

Miliary gout: A rare case report from North India

Bhavya Swarnkar¹, Ayush Goel², Mukin Kumar Sonai³, Ranveer Singh Jadon², Sujay Khandpur⁴, Rajni Yadav³

Department of Dermatology, Apollo Hospitals, Bilaspur, Chhattisgarh, Departments of 2Medicine, 3Pathology and 4Dermatology and Venereology, All India Institute of Medical Sciences, New Delhi, India.



*Corresponding author: Ranveer Singh Jadon, Department of Medicine, All India Institute of Medical Sciences, New Delhi, India.

dr.ranveerjadon@yahoo.co.in

Received: 10 June 2024 Accepted: 19 July 2024 Published: 24 August 2024

DOI 10.25259/CSDM_86_2024

Quick Response Code:



Dear Sir.

The atypical presentations of gout include miliary, bullous, papular, ulcerative, and verrucous. [1,2] Miliary gout presents as "milia-like" papules over the body. Herewith, we report a rare case of miliary gout to bring this to the notice of dermatologists and physicians for the early diagnosis and treatment of gout.

A 54-year-old man presented to the Department of Medicine with cardiogenic shock. He was a known case of rheumatic heart disease. A dermatology opinion was taken for cutaneous lesions.

There was a history suggestive of psoriasis for the past 7-10 years for which he used to apply topical steroid on and off. He had a history of intermittent pain over multiple joints including joints of the hands, wrists, elbows, knees, and ankle joints for the past two years. The pain was asymmetrical and was not associated with morning stiffness or history suggestive of enthesitis. Some of the affected joints showed erythematous swelling with mild or no associated pain. The patient did not get evaluated for the same and took over-the-counter analgesics with temporary relief. He complained of asymptomatic raised hard skin lesions over the body for the past one year. He was an occasional alcohol user. The patient had a body mass index of 24.9 kg/m², and on mucocutaneous examination, there were multiple hard, yellowish-white discrete, non-tender, papules over normal to erythematous appearing skin over bilateral shins [Figure 1], forearms, palms, and trunk. There was erythematous swelling over the second right metacarpophalangeal joint with evidence of yellowish-white nodules inside it [Figure 2]. Based on history and examination, differentials of miliary calcinosis cutis and miliary gout were kept. Punch biopsy from shin papule showed multiple nodular deposits of eosinophilic fibrillar to homogenous amorphous gouty deposits in the dermis surrounded by a palisade of histiocytes and histiocytic giant cells, characteristic of gouty deposits [Figures 3 and 4]. The biochemical analysis revealed a high serum uric acid level of 12.9 mg/dL, anemia of chronic disease, deranged kidney function test (urea 82 mg%, creatinine 2.1 mg%), high C-reactive protein (21.7 mg/dL), raised rheumatoid factor (64 IU/mL), and negative anti-cyclic citrullinated peptide (anti-CCP) antibody. Serum calcium, phosphate, and parathyroid hormone were normal. X-ray of the joints revealed juxtaarticular osteopenia. Based on the morphology of the cutaneous lesions, high serum uric acid level, and histopathology, a final diagnosis of miliary gout was made and the patient was advised to avoid alcohol, a diet low in meat, and start febuxostat 40 mg once daily. However, within a few days, the patient died due to cardiac failure.

This is an open-access article distributed under the terms of the Creative Commons Attribution-Non Commercial-Share Alike 4.0 License, which allows others to remix, transform, and build upon the work non-commercially, as long as the author is credited and the new creations are licensed under the identical terms. ©2024 Published by Scientific Scholar on behalf of CosmoDerma

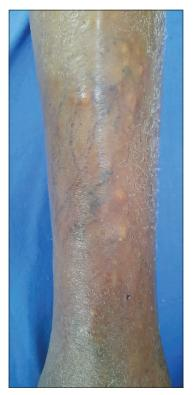

Figure 1: Multiple hard, yellowishwhite discrete, non-tender, and papules over normal to erythematous appearing skin over shin.

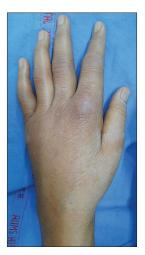

Figure 2: Erythematous swelling over second right MCP joint with yellowishwhite nodules inside it (nodules are not clear in picture).

Gout is a common systemic metabolic disorder caused by abnormal uric acid metabolism. Untreated gouty arthritis can result in intra-dermal and deeper deposition of monosodium

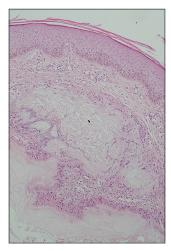

Figure 3: Eosinophilic amorphous gouty deposits with surrounding cells and lymphoid giant proliferation in the dermis (× 10, H and E Stain).

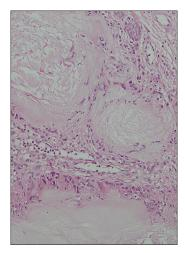

Figure 4: Eosinophilic amorphous gouty deposits with surrounding giant cells and lymphoid proliferation in the dermis (× 20, H and E Stain).

urate (MSU) crystals in the fat usually over the peri-articular area, cartilage or over normal skin resulting in chronic cutaneous tophaceous gout. [2] Individuals with long-duration gouty arthritis, psoriasis, renal insufficiency, and lack of consistent use of urate-lowering therapy (as in our case) are at high risk of intradermal tophi formation. Psoriasis predisposes to hyperuricemia by activating Th1 and Th17 pathways which play a role in the pathogenesis of gout. This common cytokine pathway might point toward the association between gout and psoriasis. In addition, an increased keratinocyte turnover rate leads to increased purine metabolites causing increased serum uric acid levels. Genetic factors and metabolic syndrome also link psoriasis with gout.^[3,4]

A miliarial gout is a rare form of chronic tophaceous gout, which presents as "milia-like" papules containing white, cream, or yellow-colored material on an erythematous base on the skin over various body parts.[1] The pathogenesis of intra-dermal tophaceous gout is yet to be elucidated, but it has been hypothesized that the rate of formation of urate crystals exceeds the handling capability of macrophages or probably the failure of tissue macrophages to differentiate to an endpoint, which does not produce a proinflammatory response to MSU crystal uptake.

There are few reports of miliary gout worldwide [Table 1]. Diagnosis of cutaneous tophaceous gout can be made by seeing amorphous crystalline material with surrounding granulomatous inflammation in histopathology and negatively birefringent needle-like crystals on polarized microscopy. X-ray of joints in gouty arthritis shows juxtaarticular erosions with sclerotic margins and overhanging edges with normal periarticular bone density and preserved joint space until the disease has reached late stage but it can

be normal (as seen in our patient) as mentioned in report by Aguayo et al.[2] The main differential is rheumatoid arthritis with calcinosis cutis. Both can be differentiated by serological and biochemical investigations. In our patient, rheumatoid arthritis with calcinosis cutis was ruled out by normal biochemical profile, along with negative anti-CCP level and skin histopathology findings. Others include pseudogout, oxalosis, and rheumatoid nodules. They are tabulated in Table 2. The treatment of chronic gout aims to prevent gout progression and flares, eliminate any MSU deposits, and prevent further tophus formation. Xanthine oxidase inhibitors (febuxostat and allopurinol) are the first-line treatment options followed by uricosuric agents (probenecid). This case is interesting given a rare cutaneous manifestation of chronic gout, that is, miliary gout. This also intends to sensitize physicians and dermatologists about this rare entity for its early diagnosis and management to prevent catastrophic outcomes such as renal failure, cardiac failure, and death.

CNI	37	A 41		W · · ·	0	TT 4 4 *
S. No.	Year	Author	Cutaneous manifestations	X-ray joints	Serum uric acid	Treatment given
1.	2007	Shukla et al.[1]	Papules over forearms and shins	_	13243.23 mg/dL	Allopurinol and colchicine
2.	2013	Aguayo et al.[2]	Papules over left shin with underlying gouty panniculitis	Normal	11.4 mg/dL (2.0–7.0 mg/dL)	Allopurinol
3.	2013	Lo <i>et al</i> . ^[5]	Yellow nodules over forearms, shoulders and upper torso and tophi over finger joints, hands	Features consistent with gouty arthritis	55.176 mg/dL	Colchicine and prednisone followed by allopurinol
4.	2014	Mireku et al. ^[6]	Papules over MCP joints of his hands, knees, abdomen, extensor forearms and thighs	-	Normal	-
5.	2015	Kirchhof et al.[7]	Papules and nodules thighs and legs	-	12810.798 mg/dL	Allopurinol and colchicine
6.	2016	Hung et al.[8]	Papules and plaques over elbows, knees, and upper arms	_	10.7mg/dL (2.3–7.0 mg/dL)	-
7.	2017	Gianfaldoni et al. ^[9]	Papules and nodules over b/l elbows	Normal	15.0 mg/dL	Allopurinol
8.	2018	Sadovici-Bobeica <i>et al.</i> ^[10]	White papules with carpal tunnel syndrome	-	6.1 mg/dL	_
9.	2018	Kim <i>et al.</i> ^[11]	Papules over pretibial areas with tophaceous nodules over periarticular areas	-	11.4 mg/dL	-
10.	2019	Pradhan et al. ^[12]	Periarticular subcutaneous tophi, disseminated intradermal form, ulcerative, and miliarial tophi (palms, tips of fingers)	There was destruction of bilateral MTP joints and first IP joint of right foot. There were multiple juxta-articular joint erosions with sclerosis and overhanging margin	16.2 mg/dL	Allopurinol
11.	2020	Parlindungan et al.[13]	Nodules and ulcers over Trunk and extremities	-	11.5 mg/dL (3.4–7.0 mg/dL)	Steroid, colchicine and allopurinol

Table 2: Differential diagnoses of miliary gout with joint involvement. S.No Differential Classical features 1. Calcinosis cutis Positive anti-CCP antibody. with Rheumatoid Destructive symmetric peripheral polyarthritis with skin nodules. arthritis Histopathology of calcinosis cutis shows amorphous basophilic deposits in the dermis with surrounding foreign giant cell infiltrate and positive staining with Von Kossa stain Monoarticular arthritis. 2. Pseudogout It shows basophilic amorphous calcium deposits with rhomboid-shaped crystals surrounded by chronic inflammatory infiltrate in skin tissue histology 3. Oxalosis Symmetric polyarticular arthritis, nephrolithiasis, and skin nodules. Skin biopsy shows yellow-brown rhomboid crystals surrounded by histiocytes in the dermis and subcutis. Multicolored, birefringent crystals are observed in polarized microscopy 4. Rheumatoid Destructive symmetric peripheral polyarthritis with skin nodules. nodules with Positive anti-CCP antibody. Histology of skin nodules shows red granuloma with a central area of necrotic Rheumatoid collagen surrounded by eosinophilic fibrin deposition, which in turn is surrounded by palisading chronic arthritis inflammatory cells. Around this layer, there is vascular connective tissue rich in plasma cells

Acknowledgement

CCP: Cyclic citrullinated peptide

Dr. Sindhuja Tekumalla for help with the clinical diagnosis and evaluation of the patient.

Ethical approval

The Institutional Review Board approval is not required.

Declaration of patient consent

The authors certify that they have obtained all appropriate patient consent.

Financial support and sponsorship

Nil.

Conflicts of interest

There are no conflicts of interest.

Use of artificial intelligence (AI)-assisted technology for manuscript preparation

The authors confirm that there was no use of artificial intelligence (AI)-assisted technology for assisting in the writing or editing of the manuscript and no images were manipulated using AI.

REFERENCES

- Shukla R, Vender RB, Alhabeeb A, Salama S, Murphy F. Miliarial gout (a new entity). J Cutan Med Surg 2007;11:31-4.
- Aguayo RS, Baradad M, Soria X, Abal L, Sanmartín V, Egido R, et al. Unilateral milia-type intradermal tophi associated with underlying urate subcutaneous deposition: An uncommon cutaneous presentation of gout. Clin Exp Dermatol

2013;38:622-5.

- Wei JCC, Chang YJ, Wang YH, Yeh CJ. The risk of gout in patients with psoriasis: A population-based cohort study in Taiwan. Clin Epidemiol 2022;14:265-73.
- 4. Lobato LC, Coutinho JC, Frota MZ, Schettini AP, Santos M. Chronic tophaceous gout in patients with psoriasis. An Bras Dermatol 2017;92:104-6.
- 5. Lo TE, Racaza GZ, Penserga EG. "Golden Kernels within the skin": Disseminated cutaneous gout. BMJ Case Rep 2013;2013:bcr2013009735.
- Mireku KA, Burgy JR, Davis LS. Miliarial gout: A rare clinical presentation. J Am Acad Dermatol 2014;71:e17-8.
- Kirchhof MG, Collins D, Crawford RI, Au S. Multiple cutaneous creamy papules and nodules: A case of miliarial gout. J Cutan Med Surg 2015;19:317-9.
- Hung TL, Wang WM, Chiang CP. Miliarial gout: A rare presentation of extensive cutaneous tophi. QJM Int J Med 2016;109:811-2.
- Gianfaldoni S, Gianfaldoni R, Tchernev G, Wollina U, Guarneri C, Fioranelli M, et al. Asymptomatic papules and subcutaneous nodules as first sign of gout. Open Access Maced J Med Sci 2017;5:511-4.
- 10. Sadovici-Bobeica V, Mazur-Nicorici L, Nicorici A, Şalaru V, Loghin-Oprea N, Garabajiu M, et al. Chronic miliarial gout associated with carpal tunnel syndrome: A very rare clinical presentation. Eur J Case Rep Intern Med 2018;5:000926.
- 11. Kim M, Lee SI, Cheon YH. Unusual milia-type intradermal tophi in a patient with gout. Korean J Intern Med 2020;35:736-7.
- 12. Pradhan S, Sinha R, Sharma P, Sinha U. Atypical cutaneous presentation of chronic tophaceous gout: A case report. Indian Dermatol Online J 2020;11:235.
- 13. Parlindungan F, Setiyohadi B, Arisanti R. Disseminated cutaneous tophi in a patient with chronic tophaceous gout and renal impairment: A case report of a rare manifestation of gout. Am J Case Rep 2020;21:e919349.

How to cite this article: Swarnkar B, Goel A, Sonai MK, Jadon RS, Khandpur S, Yadav R. Miliary gout: A rare case report from North India. CosmoDerma. 2024;4:109. doi: 10.25259/CSDM_86_2024